

## Product datasheet for CS809051

## **Tissue FFPE Sections, Lymphoid tissue**

## **Product data:**

OriGene Technologies, Inc.

9620 Medical Center Drive, Ste 200 Rockville, MD 20850, US Phone: +1-888-267-4436 https://www.origene.com techsupport@origene.com EU: info-de@origene.com CN: techsupport@origene.cn

Product Type:FFPE SectionsDisease State:CancerDiagnosis Category:LymphomaTissue:Lymphoid tissueFrozen Sample ID:PA1547748DCase ID:CU000006828Tissue of Origin:Lymphoid tissueSite of Finding:LymphondeAppearance:TSample Diagnosis (from Pathology Verification):Lymphoma, Hodgkin, nodular lymphocyte predominantNormal:0%Tumor:10%Tumor Hypo/Acellular Stroma:0%Nerosis:0%Pathology Verification notes from H&E review:15%CASE Diagnosis (from medical center path report):Lymphoma, Hodgkin, nodular lymphocyte predominantFarsona:0%Stroma:0%		
Diagnosis Category:LymphomaTissue:Lymphoid tissueFrozen Sample ID:PA1547748DCase ID:CU000006828Tissue of Origin:Lymphoid tissueSite of Finding:LymphondeAppearance:TSample Diagnosis (from Pathology Verification:Lymphoma, Hodgkin, nodular lymphocyte predominant Pathology Verification:Normal:0%Tumor:10%Tumor Hypo/Acellular Stroma:0%Nerosis:0%Nerosis:0%Nerosis:0%Shabology Verification:15%Kerosis:0%Appearance:15%Stroma:0%Stroma:0%Stroma:0%Stroma:5%Stroma:0%Stroma:55Age:55Gender:Male	21	
Tissue:Lymphoid tissueFrozen Sample ID:PA1547748DCase ID:CU000006828Tissue of Origin:Lymphoid tissueSite of Finding:LymphondeAppearance:TSample Diagnosis (from Pathology Verification:Lymphoma, Hodgkin, nodular lymphocyte predominantNormal:75%Lesional:0%Tumor Hypo/Acellular Stroma:0%Nerrosis:0%Netrosis:0%Retrosis:0%Apthology Verification:15%Stroma:0%Stroma:0%Age:55Age:55Mage:55Market Pathology Verification:55MaleMale	Disease State:	Cancer
Frozen Sample ID:PA1547748DCase ID:CU000006828Tissue of Origin:Lymphoid tissueSite of Finding:Lymph nodeAppearance:TSample Diagnosis (from Pathology Verification):Tymphoma, Hodgkin, nodular lymphocyte predominantNormal:75%Lesional:0%Tumor:10%Tumor Hypo/Acellular Stroma:0%Necrosis:0%Necrosis:0%Aptendogy Verification):15%Necrosis:0%Age:0%Stroma:0%Necrosis:0%Stroma:0%Stroma:0%Stroma:0%Stroma:0%Stroma:0%Mana:0%Stroma:0%<	Diagnosis Category:	Lymphoma
Case ID:CU000006828Tissue of Origin:Lymphoid tissueSite of Finding:Lymph nodeAppearance:TSample Diagnosis (from Pathology Verification:Lymphoma, Hodgkin, nodular lymphocyte predominantNormal:0%Lesional:0%Tumor:10%Tumor Hypo/Acellular Stroma:0%Necrosis:0%Necrosis:0%Omal:15%Necrosis:0%Asthology Verification otes from H&E review:normal: 50% reactive B-cells, 50% reactive T-cellsAge:55Gender:Male	Tissue:	Lymphoid tissue
Tissue of Origin:Lymphoid tissueSite of Finding:Lymph nodeAppearance:TSample Diagnosis (from Pathology Verification:Lymphoma, Hodgkin, nodular lymphocyte predominantNormal:75%Lesional:0%Tumor:10%Tumor Hypo/Acellular Stroma:0%Nerosis:0%Nerosis:0%Stroma:15%Necrosis:0%Age:0%Stroma:15%Necrosis:0%Manal: 50% reactive B-cells, 50% reactive T-cellsStroma:10%Stroma:0%	Frozen Sample ID:	PA1547748D
Site of Finding:Lymph nodeAppearance:TSample Diagnosis (from Pathology Verification):Lymphoma, Hodgkin, nodular lymphocyte predominantNormal:75%Lesional:0%Tumor:10%Tumor Hypo/Acellular Stroma:0%Necrosis:0%Necrosis:0%Abalogy Verification):15%Necrosis:0%Appearance:0%Age:55Age:55MaleMale	Case ID:	CU000006828
Appearance:TSample Diagnosis (from Pathology Verification):Lymphoma, Hodgkin, nodular lymphocyte predominantNormal:75%Lesional:0%Tumor:10%Tumor Hypo/Acellular Stroma:0%Necrosis:0%Necrosis:0%Pathology Verification stroma:0%Necrosis:0%Stroma:0%Necrosis:0%Stroma:0%Age:55Age:55MaleMale	Tissue of Origin:	Lymphoid tissue
Normal:Lymphoma, Hodgkin, nodular lymphocyte predominantNormal:75%Lesional:0%Tumor:10%Tumor Hypo/Acellular Stroma:0%Necrosis:0%Necrosis:0%Pathology Verification notes from H&E review:0%CASE Diagnosis (from medical center path center):Umphoma, Hodgkin, nodular lymphocyte predominantAge:55Gender:Male	Site of Finding:	Lymph node
Pathology Verification):The series of the serie	Appearance:	т
Lesional:0%Tumor:10%Tumor Hypo/Acellular Stroma:0%Tumor Hypercellular Stroma:15%Pathology Verification notes from H&E review:0%CASE Diagnosis (from medical center path report):Lymphoma, Hodgkin, nodular lymphocyte predominant pathology in the structure	1 0	Lymphoma, Hodgkin, nodular lymphocyte predominant
Tumor:10%Tumor Hypo/Acellular Stroma:0%Tumor Hypercellular Stroma:15%Puthology Verification notes from H&E review:0%CASE Diagnosis (from medical center path report):Umphoma, Hodgkin, nodular lymphocyte predominantAge:55Gender:Male	Normal:	75%
Tumor Hypo/Acellular Stroma:0%Tumor Hypercellular Stroma:15%Necrosis:0%Necrosis:0%Pathology Verification notes from H&E review:0%CASE Diagnosis (from medical center path report):Lymphoma, Hodgkin, nodular lymphocyte predominantAge:55Gender:Male	Lesional:	0%
Stroma:Is%Tumor Hypercellular Stroma:15%Necrosis:0%Pathology Verification notes from H&E review:normal: 50% reactive B-cells, 50% reactive T-cellsCASE Diagnosis (from medical center path report):Lymphoma, Hodgkin, nodular lymphocyte predominantAge:55Gender:Male	Tumor:	10%
Stroma:O%Necrosis:O%Pathology Verification notes from H&E review:normal: 50% reactive B-cells, 50% reactive T-cellsCASE Diagnosis (from medical center path report):Lymphoma, Hodgkin, nodular lymphocyte predominantAge:55Gender:Male		0%
Pathology Verification notes from H&E review:normal: 50% reactive B-cells, 50% reactive T-cellsCASE Diagnosis (from medical center path report):Lymphoma, Hodgkin, nodular lymphocyte predominantAge:55Gender:Male	• •	15%
notes from H&E review:CASE Diagnosis (from medical center path report):Lymphoma, Hodgkin, nodular lymphocyte predominantAge:55Gender:Male	Necrosis:	0%
medical center path report):Age:55Gender:Male		normal: 50% reactive B-cells, 50% reactive T-cells
Gender: Male	medical center path	Lymphoma, Hodgkin, nodular lymphocyte predominant
	Age:	55
Tumor Grade: Not Reported	Gender:	Male
	Tumor Grade:	Not Reported



This product is to be used for laboratory only. Not for diagnostic or therapeutic use. ©2022 OriGene Technologies, Inc., 9620 Medical Center Drive, Ste 200, Rockville, MD 20850, US

<b>GRIGENE</b> Tissue FFPE Sections, Lymphoid tissue – CS809051	
Minimum Stage Grouping:	Ι
T (Extent of Primary Tumor):	Not applicable
N (Lymph node metastasis):	Not applicable
M (Distant metastasis):	Not applicable
Diagnostic Test Results:	CD3 ~ Leu4 ~ UCHT1 ! by IHC,Negative; EBV latent membrane protein 1 ~ LMP1 ! by IHC,Negative; CD57 ~ Leu7 ~ HNK1 ~ Natural Killer Cell Marker ! by IHC,Negative; CD45 ~ Leukocyte common antigen ! by IHC,Positive; CD30 ~ Ki1 ! by IHC,Negativ
Storage:	Store FFPE tissue sections at +4°C.
<b>e</b> . 1.11.	

**Stability:** All FFPE tissue sections are stable for 1 year from date of purchase.

## **Product images:**

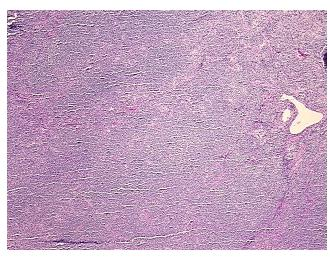

4x Image

This product is to be used for laboratory only. Not for diagnostic or therapeutic use. ©2022 OriGene Technologies, Inc., 9620 Medical Center Drive, Ste 200, Rockville, MD 20850, US 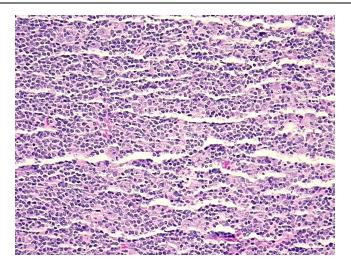

20x Image

This product is to be used for laboratory only. Not for diagnostic or therapeutic use. ©2022 OriGene Technologies, Inc., 9620 Medical Center Drive, Ste 200, Rockville, MD 20850, US