

## Product datasheet for CS808925

## **Tissue FFPE Sections, Heart**

## **Product data:**

OriGene Technologies, Inc.

9620 Medical Center Drive, Ste 200 Rockville, MD 20850, US Phone: +1-888-267-4436 https://www.origene.com techsupport@origene.com EU: info-de@origene.com CN: techsupport@origene.cn

Disease State:Other DiseaseDiagnosis Category:CardiomyopathyTissue:HeartFrozen Sample ID:PA15476FF4Case ID:CU000006795Tissue of Origin:HeartSite of Finding:HeartAppearance:LAppearance:O%Normal:0%Lesional:100%Tumor:0%Tumor Hypo/Acellular Stroma:O%Nerrosis:0%Nerrosis:0%Stending Strom Stroma:O%Nerrosis:0%Stending Strom Stroma:Social CardiomyopathyStending Strom Stroma:O%Stending Strom Stroma:Social CardiomyopathyStending Strom Stroma:Social CardiomyopathyStending Strom Stroma:Social CardiomyopathyAppearance:Store FFPE tissue sections at +4°C.	Product Type:	FFPE Sections
Tissue:HeartFrozen Sample ID:PA15476FF4Case ID:CU000006795Tissue of Origin:HeartSite of Finding:HeartAppearance:LSample Diagnosis (from Pathology Verification):CardiomyopathyNormal:0%Lesional:100%Tumor:0%Tumor Hypo/Acellular Stroma:0%Nernosi:0%Nernosi:0%Stroma:<	Disease State:	Other Disease
Frozen Sample D:PA15476FF4Case D:CU000006795Tissue of Origin:HeartSite of Finding:LAppearance:LSample Diagnosis (from pathology Verification:GradiomyopathyNormal:0%Lesional:100%Tumor:0%Stromer:0%Stromer:0%Normal:0%Stromer:	Diagnosis Category:	Cardiomyopathy
Case ID:CU000006795Tissue of Origin:HeartSite of Finding:HeartAppearance:LAppearance:CardiomyopathySample Diagnosis (from pathology Verification:GardiomyopathyNormal:0%Lesional:10%Tumor:0%Tumor Hypo/Acellular Stroma:0%Necrosis:0%Necrosis:0%Necrosis:0%Abblogy VerificationSion: 70% abnormal myocardiocytes, 30% subendocardial scarNecrosis:0%Aste Diagnosis (from medical center patho seroni:Sion: 70% abnormal myocardiocytes, 30% subendocardial scarAge:51Age:51FemaleFemale	Tissue:	Heart
Tissue of Origin:HeartSite of Finding:HeartAppearance:LAppearance:Cardiomyopathybambe Diagnosis (from pathology Verification:O%Normal:0%Lesional:100%Tumor:0%Stroma:0%Numor Hypo/Acellular Stroma:0%Necrosis:0%Necrosis:0%Appearance:0%Stroma:0%Necrosis:0%Appearance:0%Appearance:0%Stroma:0%Stroma:0%Appearance:0%Stroma:0% <th>Frozen Sample ID:</th> <th>PA15476FF4</th>	Frozen Sample ID:	PA15476FF4
Site of Finding:HeartAppearance:LSample Diagnosis (from Pathology Verification:CardiomyopathyNormal:0%Lesional:100%Tumor:0%Tumor Hypo/Acellular Stroma:0%Normal:0%Normal:0%Stroma:0%Stroma:0%Necrosis:0%Necrosis:0%Aste Diagnosis (from Medical center path eport):Scromander Stromander Stromande	Case ID:	CU000006795
Appearance:LAppearance:CardiomyopathySample Diagnosis (from Pathology Verification):CardiomyopathyNormal:0%Lesional:100%Tumor:0%Tumor Hypo/Acellular Stroma:0%Question Hypor Acellular Stroma:0%Necrosis:0%Necrosis:0%CASE Diagnosis (from Medical center path eport):CardiomyopathyAge:51Ender:51	Tissue of Origin:	Heart
Normal:CardiomyopathyNormal:0%Lesional:100%Tumor:0%Tumor:0%Tumor Hypo/Acellular Stroma:0%Necrosis:0%Necrosis:0%Stability Strome H&E review:0%CASE Diagnosis (from medical center path report):CardiomyopathyAge:51FemaleFemale	Site of Finding:	Heart
Pathology Verification:Normal:0%Normal:0%Lesional:100%Tumor:0%Tumor Hypo/Acellular Stroma:0%Necrosis:0%Necrosis:0%Pathology Verification notes from H&E review:lesion: 70% abnormal myocardiocytes, 30% subendocardial scarCASE Diagnosis (from medical center path report):CardiomyopathyAge:51FemaleFemale	Appearance:	L
Lesional:100%Tumor:0%Tumor Hypo/Acellular Stroma:0%Cumor Hypercellular Stroma:0%Necrosis:0%Necrosis:0%Stability Stroma:0%CASE Diagnosis (from medical center path report):CardiomyopathyAge:51Stroma:51<		Cardiomyopathy
Tumor:0%Tumor Hypo/Acellular Stroma:0%Dumor Hypercellular Stroma:0%Necrosis:0%Necrosis:0%CASE Diagnosis (from medical center path scrosi):cardiomyopathyAge:51Stender:51Gender:56	Normal:	0%
Tumor Hypo/Acellular Stroma:0%Tumor Hypercellular Stroma:0%Necrosis:0%Necrosis:0%Strome:0%<	Lesional:	100%
Stroma:0%Tumor Hypercellular Stroma:0%Necrosis:0%Pathology Verification notes from H&E review:0%CASE Diagnosis (from medical center path report):Lesion: 70% abnormal myocardiocytes, 30% subendocardial scarAge:51Gender:Female	Tumor:	0%
Stroma:OKNecrosis:0%Pathology Verification notes from H&E review:lesion: 70% abnormal myocardiocytes, 30% subendocardial scarCASE Diagnosis (from medical center path report):CardiomyopathyAge:51Gender:Female	• •	0%
Pathology Verification notes from H&E review:lesion: 70% abnormal myocardiocytes, 30% subendocardial scarCASE Diagnosis (from medical center path report):CardiomyopathyAge:51Gender:Female	• •	0%
notes from H&E review:CardiomyopathyCASE Diagnosis (from medical center path report):CardiomyopathyAge:51Gender:Female	Necrosis:	0%
medical center pathreport):Age:51Gender:Female		lesion: 70% abnormal myocardiocytes, 30% subendocardial scar
Gender: Female	medical center path	Cardiomyopathy
	Age:	51
Store FFPE tissue sections at +4°C.	Gender:	Female
5	Storage:	Store FFPE tissue sections at +4°C.

This product is to be used for laboratory only. Not for diagnostic or therapeutic use. ©2022 OriGene Technologies, Inc., 9620 Medical Center Drive, Ste 200, Rockville, MD 20850, US

Stability:

All FFPE tissue sections are stable for 1 year from date of purchase.

## Product images:



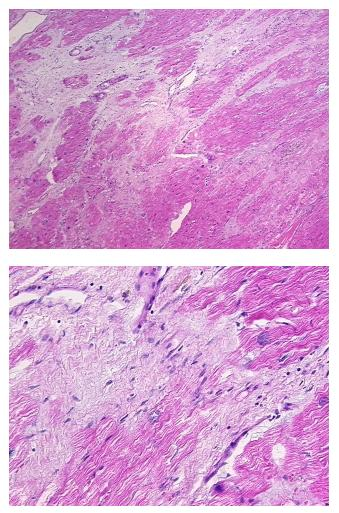

4x Image

20x Image

This product is to be used for laboratory only. Not for diagnostic or therapeutic use. ©2022 OriGene Technologies, Inc., 9620 Medical Center Drive, Ste 200, Rockville, MD 20850, US