

Product datasheet for CS528672

Frozen Tissue Sections, Pancreas

Product data:

OriGene Technologies, Inc.

9620 Medical Center Drive, Ste 200 Rockville, MD 20850, US Phone: +1-888-267-4436 https://www.origene.com techsupport@origene.com EU: info-de@origene.com CN: techsupport@origene.cn

Disease State:Other DiseaseDiagnosis Category:PancreatitisTissue:PancreasFrozen Sample ID:FR00301F1Case ID:C1000010780Tissue of Origin:PancreasSite of Finding:PancreasAppearance:LAppearance:Noncreatitis, chronicPathology Verification:9%Tumor:0%Tumor:0%Tumor Hyper Cellular Stroma:0%Nercesis:0%Nercesis:0%Stease Stroma:0%Nonormal architecture in lesional component, marked fibrosis, focal calcification, homosiderin deposition, and cystic degenerationAge:36Gase:36Gener:MaleBurne:Male	Product Type:	Frozen Sections
Tissue:PancreasFrozen Sample ID:FR00301F1Case ID:C10000010780Tissue of Origin:PancreasSite of Finding:PancreasAppearance:LSample Diagnosis (from Pathology Verification:Pancreatitis, chronicNormal:0%Lesional:100%Tumor:0%Tumor Hypo/Acellular Stroma:0%Nercosis:0%Nercosis:0%Nercosis:0%Nencosis:0%Nercosis:0%Nercosis:0%Appeorence:0%Stroma:0%Nercosis:0%Nencosis:0%Appeorence:0%Stroma:0%Nencosis:0%Age:0%	Disease State:	Other Disease
Frozen Sample ID:RR000301F1Case ID:C0000010780Tissue of Origin:PancreasSite of Finding:PancreasAppearance:LAppearance:Norneal:Normal:%Obigo Verification:%ID:ModeStrone:%Omore Hypor/Acellular Strome:%Nerrosis:%Nerrosis:%Appearance:%Automotive Hypor/Acellular Strome:%Nerrosis:%Automotive Hypor/Acellular Strome:%Automotive Hypor/Acellular Strome:% <t< td=""><td>Diagnosis Category:</td><td>Pancreatitis</td></t<>	Diagnosis Category:	Pancreatitis
Case ID:Cl000010780Tissue of Origin:PancreasSite of Finding:PancreasAppearance:LSample Diagnosis (from Pathology Verification)Pancreatitis, chronicNormal:0%Lesional:100%Tumor:0%Tumor:0%Tumor Hypo/Acellular Stroma:0%Necrosis:0%Necrosis:0%Omega Stroma:0%Necrosis:0%Oscillation (Strom H&E review)Monormal architecture in lesional component, marked fibrosis, focal calcification, hemosiderin deposition, and cystic degenerationAste Diagnosis (from medical center path review)Pancreatitis, chronicAge:36Age:36Gender:Male	Tissue:	Pancreas
Tissue of Origin:PancreasSite of Finding:PancreasAppearance:LSample Diagnosis (from Pathology Verification)Pancreatitis, chronicNormal:0%Lesional:100%Tumor:0%Tumor Hypo/Acellular Stroma:0%Nercosis:0%Nercosis:0%Nercosis:0%Actional Stroma:0%Stroma:0%Nercosis:0%Actional Stroma:0%Nercosis:0%Actional Stroma:0%Stroma:0%Actional Stroma:0%Actional Stroma:0%Actional Stroma:0%Stroma:0%Actional Stroma:0%Actional Stroma	Frozen Sample ID:	FR000301F1
Site of Finding:PancreasAppearance:LSample Diagnosis (from Pathology Verification):Pancreatitis, chronicNormal:0%Lesional:100%Tumor:0%Tumor:0%Tumor Hypo/Acellular Stroma:0%Nernalis0%Nernone:0%Stroma:0%Stroma:0%Stroma:0%Necrosis:0%Necrosis:0%Aces from H&E review report):Nonormal architecture in lesional component, marked fibrosis, focal calcification, hemosiderin deposition, and cystic degenerationAge:36Gender:Male	Case ID:	CI0000010780
Appearance:LSample Diagnosis (from Pathology Verification:Pancreatitis, chronicNormal:0%Lesional:100%Tumor:0%Tumor:0%Tumor Hypo/Acellular Stroma:0%Necrosis:0%Necrosis:0%Pathology Verification notes from H&E review:0%CASE Diagnosis (from medical center path report):No normal architecture in lesional component, marked fibrosis, focal calcification, hemosiderin deposition, and cystic degenerationAge:36Gender:Male	Tissue of Origin:	Pancreas
Normal:Pancreatitis, chronicNormal:0%Lesional:100%Tumor:0%Tumor:0%Tumor Hypo/Acellular Stroma:0%Normal:0%Necrosis:0%Pathology Verification notes from H&E review0%Restores from H&E review enory:Nonormal architecture in lesional component, marked fibrosis, focal calcification, hemosiderin deposition, and cystic degenerationAge:36Gender:Male	Site of Finding:	Pancreas
Pathology Verification):Normal:0%Lesional:100%Tumor:0%Tumor Hypo/Acellular Stroma:0%Q0%Pathology Verification notes from H&E review:0%Normal architecture in lesional component, marked fibrosis, focal calcification, hemosiderin deposition, and cystic degenerationCASE Diagnosis (from medical center path report):Pancreatitis, chronicAge:36Gender:Male	Appearance:	L
Lesional:100%Tumor:0%Tumor Hypo/Acellular Stroma:0%Decrosis:0%Necrosis:0%Ashology Verification order from H&E reviewNonomal architecture in lesional component, marked fibrosis, focal calification, ensosied califications, component, marked fibrosis, focal califications, ensosied califications, component, marked fibrosis, componen		Pancreatitis, chronic
Tumor:0%Tumor Hypo/Acellular Stroma:0%Dumor Hypercellular Stroma:0%Necrosis:0%Necrosis:0%Pathology Verification notes from H&E reviewNo normal architecture in lesional component, marked fibrosis, focal calcification, hemosiderin deposition, and cystic degenerationCASE Diagnosis (from report):Pancreatitis, chronicAge:36Gender:Male	Normal:	0%
Tumor Hypo/Acellular Stroma:0%Tumor Hypercellular Stroma:0%Necrosis:0%No.0%CASE Diagnosis (from nedical center path ceport):No normal architecture in lesional component, marked fibrosis, focal calcification, hemosiderin deposition, and cystic degenerationAge:36Gender:Male	Lesional:	100%
Stroma:Tumor Hypercellular Stroma:0%Necrosis:0%Necrosis:0%No normal architecture in lesional component, marked fibrosis, focal calcification, hemosiderin deposition, and cystic degenerationCASE Diagnosis (from medical center path report):Pancreatitis, chronicAge:36Gender:Male	Tumor:	0%
Stroma:Necrosis:0%Pathology Verification notes from H&E review:No normal architecture in lesional component, marked fibrosis, focal calcification, hemosiderin deposition, and cystic degenerationCASE Diagnosis (from medical center path report):Pancreatitis, chronicAge:36Gender:Male		0%
Pathology Verification notes from H&E review:No normal architecture in lesional component, marked fibrosis, focal calcification, hemosiderin deposition, and cystic degenerationCASE Diagnosis (from medical center path report):Pancreatitis, chronicAge:36Gender:Male		0%
notes from H&E review:hemosiderin deposition, and cystic degenerationCASE Diagnosis (from medical center path report):Pancreatitis, chronicAge:36Gender:Male	Necrosis:	0%
medical center path report):Age:36Gender:Male		·
Gender: Male	medical center path	Pancreatitis, chronic
	Age:	36
	Gender:	Male
Race: White or Caucasian	Race:	White or Caucasian



This product is to be used for laboratory only. Not for diagnostic or therapeutic use. ©2022 OriGene Technologies, Inc., 9620 Medical Center Drive, Ste 200, Rockville, MD 20850, US

	Frozen Tissue Sections, Pancreas – CS528672
--	---

Storage: Store frozen tissue sections at -80°C.

Stability:All frozen tissue sections are stable for 1 year from date of purchase if stored at -80°C
without repeated freeze/thaws.

Product images:

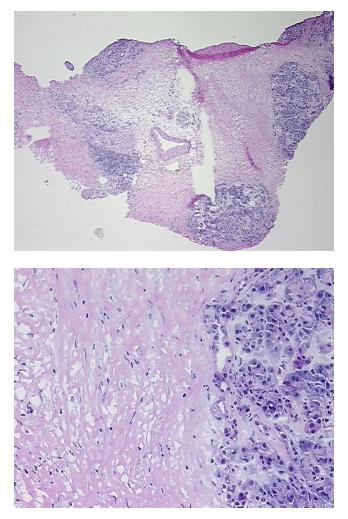

4x Image

20x Image

This product is to be used for laboratory only. Not for diagnostic or therapeutic use. ©2022 OriGene Technologies, Inc., <u>9620 Medical Center Drive, Ste 200, Rockville, MD 20850, US</u>